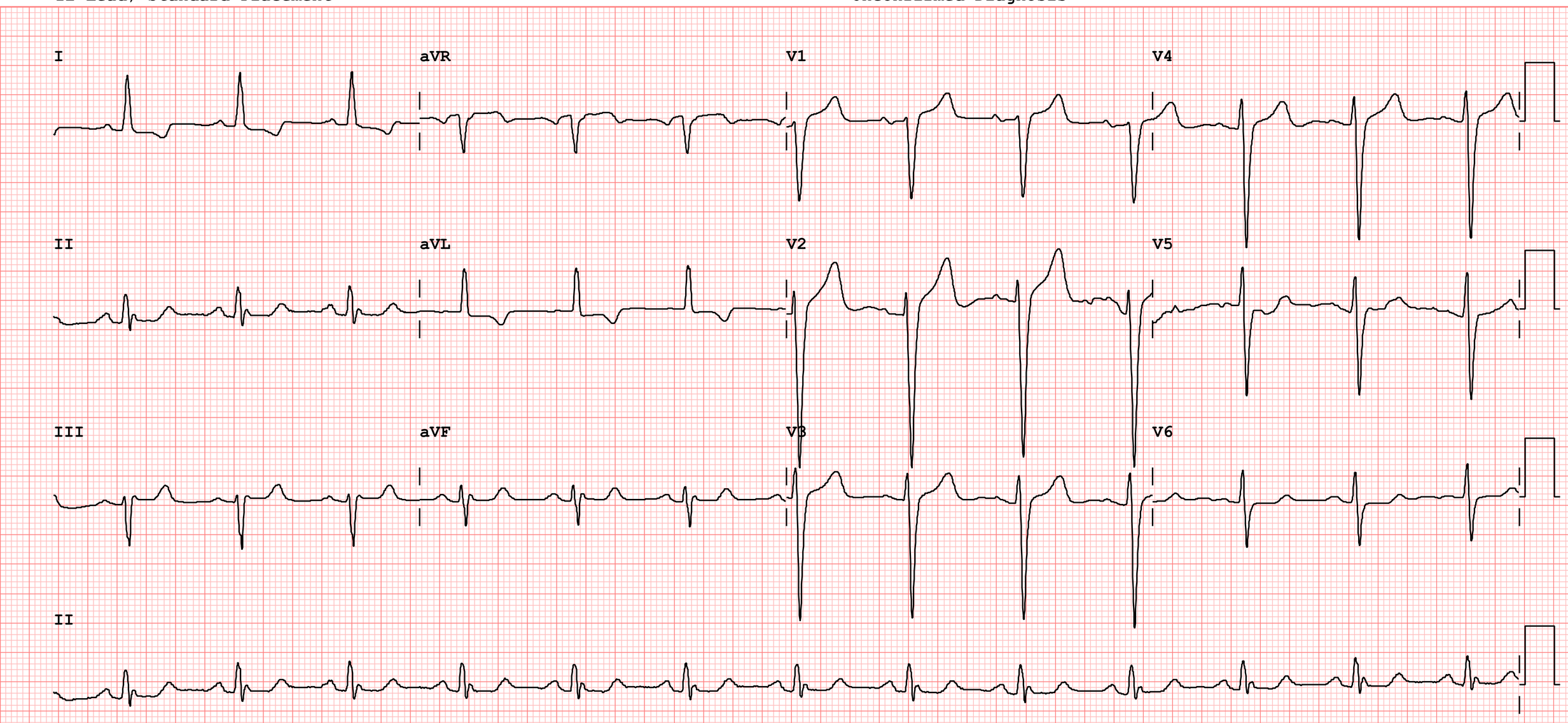
VINUKONDA RAJU 20/07/2024 11:21:45

47 Years Male SRINIVASA HEART CENTRE,HNK,WGL.

Rate	79	. SINUS RHYTHM	normal P axis, V-rate 50- 99
RR	759	. CONSIDER LEFT ATRIAL ENLARGEMENT	wide or notched P waves
PR	171	. PROBABLE LVH WITH SECONDARY REPOL ABNRM	multiple LVH criteria
QRSD	118	. ANTERIOR ST ELEVATION, PROBABLY DUE TO LVH	ST >0.20 mV in V1-V4 & LVH
QT	383		
QTcB	440		
QTcF	420		
--AXIS--			
P	60		
QRS	3		
T	125		

- ABNORMAL ECG -

12 Lead; Standard Placement Unconfirmed Diagnosis



Device: Speed: 25 mm/sec Limb: 10 mm/mV Chest: 10.0 mm/mV F 60~ 0.15-150 Hz 100B CL P?